The submandibular salivary gland microscopic morphology of the adult African giant pouched rat (*Cricetomys gambianus*, waterhouse-1840)

Ikpegbu, E.^{*}, Nlebedum, U.C., Nnadozie, O., Agbakwuru, I.O.

Department of Veterinary Anatomy, Michael Okpara University of Agriculture Umudike, Abia State, Nigeria

Abstract:

Key words:

Submandibular gland, histology, myoepithelial cells, african giant pouched rat

Correspondence

Ikpegbu, E. Department of Veterinary Anatomy, Michael Okpara University of Agriculture Umudike, Abia State, Nigeria Tel: +234 8060775754 Fax: +234 8060775754 Email: fikpegbu@yahoo.com

Received: 13 March 2013 Accepted: 14 May 2013

Introduction

The major mammalian salivary glands include the mandibular, submandibular, parotid, sublingual and zygomatic glands, while the minor are the buccal, labial,lingual and palatine glands (Poddar and Jacob, 1977; Singh, 2003; Samuelson, 2007). These glands usually consist of two sections: the secretory and transport ducts (Martinez-Madrigal and Micheau, 1989; Sato and Miyoshi, 1998). The secretions from

BACKGROUND: In the present study, the submandibular salivary gland microscopic morphology of the adult African giant pouched rat was investigated. This study was carried out to provide the basic histology of this organ in the giant pouched rat, to accompany the dearth of information of its microscopic architecture in the available literature. This becomes of even higher importance when considering the possible use of this species of rodent as a future laboratory animal to replace the Winster rat, because of its bigger size and the possibility of domesticating the giant pouched rat as a ready source of animal protein. In addition, the need to understand the digestive biology to help animal nutritionists in feeding formulation may also be achieved. The histology revealed the presence of both serous and mucus secretory acini. Some mucus cells showed serous demilumes. The myoeithelial cells were seen around the secretory cells and the intercalated ducts. The serous gland region with more relatively profuse intralobular ducts was larger in size than the mucus gland region. The intralobular ducts of intercalated and striated ducts were lined by simple cuboidal and simple columnar cells, respectively. The excretory duct was lined by the stratified cuboidal cells. The large serous glandular region reflects need for more enzymic action in the oral cavity, while the mucus glands will help produce mucin that will lubricate the digestive tract. This study, for the first time documents the normal histology of submandibular salivary gland in this species, hence filling the knowledge gap that will help further research especially on the role of myoepihelial cells in the secretory glands tumours.

> these glands, referred to as saliva, moisten the oral cavity mucosa and lubricate the dry foods before swallowing (Vissink, 2010). Its high bicarbonate content serves as a buffer in the oral cavity. It provides medium for food materials to stimulate the taste buds. It begins the digestion of carbohydrates via the digestive enzyme amylase and also controls bacterial flora by secreting lysozyme (Genkins, 1978). There are also experiments showing that it secrets IgA, potassium and resorbs sodium (Ferraris et al., 1999; Pijpe et al., 2009).

Structurally, the morphology of the submandibular gland has been described as tubuloalveolar gland, surrounded by a capsule of connective tissue septa, which in turn divides the glands into lobes and lobules. The morphology of the salivary glands has been documented in many animalssuch as the ferret (Poddar and Jacob, 1977), rats (Watanabe, 1996), free-tailed bat, Tadarida thersites (Tandler, 1998), chicken (Gargiulo, 1991), wallabies species (Lentle et al., 2002), domestic cat (Mohammadpour, 2010), pigs (Zhou et al., 2010), even scintialographic evaluation of the normal rabbits and miniature pigs' salivary glands (Hakim, 2002; Zhang 2005), but there is dearth of information on the submandibula salivary gland anatomy in the African Giant Pouched Rat (AGR) from available literature, except for its weight-length morphometry (Nzalak, 2012). The AGR is becoming an animal of importance because of its use in land mines and tuberculosis detection (Lindow, 2001; Maggie, 2003; Mott, 2004). Also the AGR is an important source of animal protein in several rural communities, so is the possibility of its domestication for commercial production (Ajayi, 1975). There is a report in the available literature on the ambition to use the AGR as a research model to replace Winster rat because of its bigger size (Dipeolu et al., 1981; Olayemi & Adeshina, 2002). This triggered the need to provide the baseline data on this organ in the AGR for further research, especially the pathogenesis of the submandibular gland tumours (Batsakis et al., 1983), and the use of salivary gland adiposity to correlate the level of liver cirrhosis in alcoholic patients (Scott et al., 1988).

Materials and Methods

Ten adult AGR of both sexes were captured in the wild from Olokoro Umuahia in Abia state, Nigeria, from March to November 2012 using metal cage traps and were used for this study. Olokoro Umuahia is in the rainforest vegetation of southern Nigeria characterized by heavy rains and thick well grown mangrove forest trees. They were immediately transferred to the veterinary anatomy laboratory of Michael Okpara University of Agriculture, Umudike, for acclimatization. During this period, the animals were fed with grasses, oil palm fruit and water ad libitum.

On the day of sacrifice, the rat was sedated with chloroform. The weight of the animal was measured with Mettler balance (Model Ohaus scout PRO-200) with a sensitivity of 0.1gm. Each rat was sacrificed according to the procedure outlined by Adeyemo and Oke (1990), and placed on dorsal recumbency. The animal was cut open through mid ventral incision from the inguinal region to the mandibular symphysis. The submandibular salivary gland was dissected out and fixed in a 10% neutral buffered formalin. The tissues were passed through graded ethanol, cleared in xylene, impregnated and embedded in paraffin wax. The sections of 5µm thickness were obtained with Leitz microtome model 1512. They were stained with haematoxylin and eosin for light microscopy examination (Bancroft and Stevens, 1977). The slides were examined and photomicrographs taken with a Motican 2001 camera (Motican, UK) attached to the Olympus microscope.

Results

At low magnification, the gland was covered by a dense regular connective tissue capsule (Figure 1). Beneath this capsule, two distinct regions were separated by thin connective tissue fibres and were clearly visible. One region contained mostly serous cells while the other contained mostly mucus cells (Figure 2). The cells of the mucus acini were triangular, rounded to wedge shaped with flattened basal nuclei (Figure1). Some mucus cells presented serous demilumes or cresents (Figure 1). The serous cells were mostly light pinkish with rounded basal nucleus (Figure 3). Myoepithelial cells were seen surrounding the secretory acini cells and the inercalated ducts (Figure 1, 3). Intercalated ducts of the simple cuboidal cells were sandwiched between the secretory acini cells (Figure 1, 3, 4). Larger striated or secretory ducts of simple columnar cells were observed in the lobules (Figure 4). The interlobular duct of stratified cuboidal cells was seen as the excretory duct (Figure 5). Generally more intralobular ducts and large gland veins were observed in the serous region (Figure 4, 5).

Discussion

This paper, for the first time in available literature,

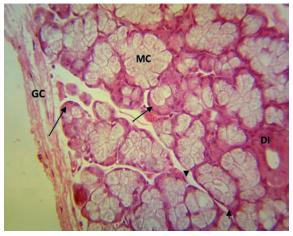

Figure 1. Section of the submandibular salivary gland mucus region showing mucus cells MC, gland capsule GC, serous demilume (black arrow), and myoepithelial cells (arrow head) surrounding the acini cells. Note the intercalated duct DI. H&E x400.

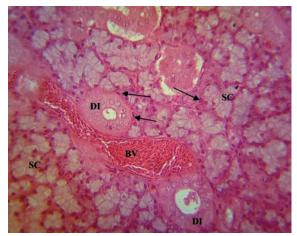

Figure 3. Section of the submandibular salivary gland serous region showing serous cells SC, mandibular vein BV, and myoepithelial cells (black arrow) surrounding the serous acini cells. Note the intercalated duct DI. H&E x400.

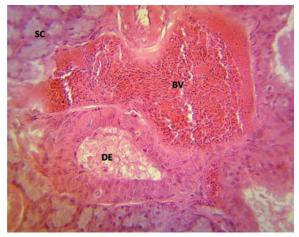

Figure 5. Section of the submandibular salivary gland serous region showing serous cells SC, excretory duct DE. Note the large gland vein BV. H&E x400.

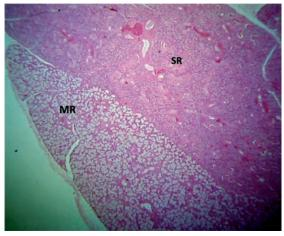

Figure 2. Section of the submandibular salivary gland showing the larger pinkish serous region SR and the smaller light staining mucus region. H&E x400.

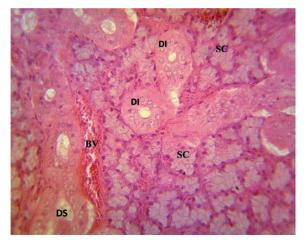

Figure 4. Section of the submandibular salivary gland serous region showing serous cells SC, intercalated ducts DI, and striated duct DS, and gland vein BV. H&E x400.

presents the histology of the AGR submandibular salivary gland. The covering dense regular connective tissue capsule is for protection of the secretory acini cells. A fibrous capsule of dense connective tissue has been reported in the European hamster-Cricetus cricetus (Khojasteh and Delashoub, 2012). The presence of both the serous and mucus cells indicates a mixed gland and this has also been reported in the European Hamster (Khojasteh and Delashoub, 2012). A seromucous parotid gland has been reported in the carnivores dog and cat, but an entire mucus submandibular salivary gland has been reported in Ferrets (Poddar and Jacob, 1977). However, in the Jaculus blanfordi it contains only serous acini (Yazadni Moghaddam et al., 2009). The study of the two regions of gland acini of serous and mucus with serous demilumes, as seen in this study, has also been reported in submandibular salivary gland of armadillo Zaedyus pichiy (Silvia et al., 2005). The seromucus gland seen in the prsent study will readily provide enzymes for digestive process and mucus for lubrication of the digestive tract. The presence of more serous cells may be an adaptation for increased digestive enzyme action in the oral cavity, especially the pouch; therefore, this pouch may not only be serving as a temporary storage sac, but also as a site for prolonged enzyme activity to aid the digestion of carbohydrates by amylase. It may also be utilized in the increasing production of antibacterial agents to reduce the rate of infection establishment in the wild (Ognean et al., 2000).

The intercalated duct of simple cuboidal epithelium functions to transport secretions from the acini cells to the striated duct. This simple cuboidal epithelium in the intercalated duct has been also reported in the other rodents (Amano et al., 2012). The striated duct of simple columnar epithelium transports secretions from the intercalated duct to the excretory duct. A tall cuboidal epithelium in the striated duct has been reported in the submandibular gland of gerbil -Meriones unguiculatus (Bazan et al., 2001). The intercalated and striated ducts are referred to as intralobular duct and, in this study, they were more in the serous region than in the mucus region. This may be a functional morphological specialization for increased transport of digestive enzymes into the oral cavity. This increases the rate of digestion by these enzymes as more serous fluid is transported per unit time, unlike the mucin from the mucus region. The less developed intralobular duct of the mucus region may reflect less need for mucin lubrication in the wild of rainforest region of Nigeria as the animals have ready access to water, fresh succulent fruits and grasses. The excretory duct of stratified cuboidal epithelium in the interlobular duct finally delivers the products of the gland into the oral cavity. The presence of stratified epithelium in the excretory duct may reflect the need for protection of underlying basement membrane for occasion action of activated serous fluid enzymes.

The myoepithelial cells surrounding the secretory acini cells and intercalated ducts provides contractile force to help expel this secretion from the acini cells and push them through the intercalated duct (Martinez-Madrigal and Micheau, 1989; Redman, 1994), through autonomic nervous stimulation (Ogawa, 2003). There is a report on the ability of the myoepithelial cells to store glycogen (Batsakis et al., 1983), but this was not demonstrated in this study. The absence of myoepithelial cells in rat parotid salivary gland and their occasional presence in human salivary gland has been reported (Ogawa, 2003). These myoepithelial cells in man have been incriminated in the pathogenesis of salivary gland tumours (Batsakis et al., 1983; Martinez-Madrigal and Micheau, 1989). The presence of the welldeveloped veins could serve as the basis to use the AGR for studies on age related changes, especially histopathologies due to the ischaemia, instead of waiting to use human necropsy specimen (Scott, 1977; Dardick et al., 1985).

The micromorphology of the AGR submandibular salivary gland from this study is a mixed gland producing both serous fluid and mucin. The larger serous acini cells may be a functional adaptation for increased rate of digestion by salivary gland enzymes in the oral cavity especially the storage pouch of the cavity. The well-developed submandibular salivary gland from this study can serve as a model for other biomedical researches like the myoepithelial cells. It may also make the AGR the animal of choice in the future research on the role of these cells in the pathogenesis of salivary gland carcinoma. Also the well-developed serous region can be used as a template for studies in digestive zymogen activities.

References

- Adeyemo, O., Oke, B.O. (1990) Comparison of the testicular and epididymal proteins of the African giant rat (Cricetomys gambianus) and laboratory rats. Tropic Vet. 8: 17-27.
- Ajayi, S.S. (1975) Observations on the biology, domestication and reproductive performance of the African giant rat (Cricetomys gambianus, Waterhouse) in Nigeria. Mammalia. 39: 343-364.
- Amano, O., Mizobe, K., Yasuhiko, B., Koji, S. (2012) Anatomy and Histology of Rodent and Human Major Salivary Glands. Acta Histochem. Cytochem. 45: 241-250.
- 4. Bancroft, J.D., Stevens, A. (1977) Theory and

Practice of Histological Techniques. Churchill Livingstone, New York, USA.

- 5. Batsakis, J.G., Kraemer, B., Sciubba, J.J. (1983) The pathology of head and neck tumors: the myoepithelial cell and its participation in salivary gland neoplasia, Part 17. Head Neck Surg. 5: 222-233.
- Bazan, E., Watanabe, I., Iyomasa, M.M., Mizusaki, C.I., Sala, M., Lopes, R.A. (2001) Morphology of the submandibular gland of the gerbil (meriones unguiculatus). A macroscopic and light microscopy study. Rev Chil Anat. 19doi: 10.4067/S0716-98682001000100010.
- Dardick, I., Jeans, M.T., Sinnott, N.M., Wittkuhn, J.F., Kahn, H.J., Baumal, R. (1985) Salivary gland components involved in the formation of squamous metaplasia. Am J Pathol. 119: 33-43.
- Dipeolu, O.O., Akinboade, O.A., Ogunji, F. (1981) Observation of the African giant rat (Cricetomys gambianus). Bull Ani Health Prod Afri. 29: 393 -397.
- Ferraris, M.E., Arriaga, A., Busso, C., Carranza, M. (1999) Histological study of parotid, submaxillary and von Ebner salivary glands in chronic alcoholics. Acta Odontol Latinoam.12: 97-102.
- Gargiulo, A.M., Lorvik, S., Ceccarelli, P., Pedini, V. (1991) Histological and histochemical studies on the chicken lingual glands. Br Poult Sci. 32: 693-702.
- Genkins, G.N. (1978) Saliva. In: The Physiology and Biochemistry of the Mouth. (4th ed.). Blackwell Scientific. Oxford, UK. p. 284-359.
- 12. Hakim, S.G., Lauer, I., Kosmehl, H., Sieg, P. (2002) The superficial mandibular gland of the rabbit: a new experimental model for scintigraphic evaluation of salivary glands. Int J Oral Maxillofac Surg. 31: 303-308.
- Lentle, R.G., Hume, I.D., Kennedy, M.S., Stafford, K.J., Potter, M.A., Springett, B.P., et al. (2002) The histology and morphometrics of the major salivary glands of four species of wallabies (Marsupialia: Macropodiae) from Kawau Island, New Zealand J Zool. 257: 403-410.
- Lindow, M. (2001) The Landmines-Sniffing Rats of the Mozambique.Time Magazine. Retrieved on 2008-06-23.
- 15. Maggie, M. (2003) Giant Rats to Sniff Out Tuberculosis. In: http/:www.NewScientist.com news service. Accessed:16/12/2008. 17:33:32 GMT.
- 16. Martinez-Madrigal, F., Micheau, C. (1989) Histology of the major salivary glands. Am J Surg Pathol. 13:

879-899.

- Mohammadpour, A.A. (2010) Anatomical and histological study of molar salivary gland in domestic cat. Iran J Vet Res. Shiraz University. 11: 164-167.
- Mott, M.B. (2004) Giant African rats used to sniff landmines. National Geographic news. In: http:// news.nationalgeographic.com.Accessed:11/09/ 2009. 07: 20: 34 GMT.
- Nzalak, J.O., Onyeanusi, B.I., Salami, S.O. (2012) Macrometric study of the digestive system of the African giant rat (Cricetomys gambianus, Waterhouse 1840). Eur J Anat. 16: 113-118.
- Ogawa, Y. (2003) Immunocytochemistry of myoepithelial cells in the salivary glands. Prog. Histochem Cytochem. 38: 343-426.
- Ognean, L., Dojana, N., Corina, R., Fiziologia, A. (2000). Ed. Presa Universitara Clujeana, (II), Cluj Napoca.
- 22. Olayemi, F.O., Oke, O.A., Oyewale, J.O., Ogunsanmi, A.O. (2001) The effect of season on the blood profile of the African Giant rat (Cricetomys gambianus, Waterhouse). Israel J. Vet. Med. 56: In: http://www. isrvma.org/article/56_4.htm. Accessed: 27/07/2007. 05:30:23 GMT.
- 23. Pijpe, J., Meijer, J.M., Bootsma, H., van der Wal, J.E., Spijkervet, F.K., Kallenberg, C.G., et al. (2009) Clinical and histologic evidence of salivary gland restoration supports the efficacy of rituximab treatment in Sjögren's syndrome. Arthritis Rheum. 60: 3251-3256.
- 24. Poddar, S., Jacob, S. (1977) Gross and microscopic anatomy of the major salivary glands of the Ferret. Acta Anat. (Basel). 98: 434-443.
- 25. Redman, R.S. (1994) Myoepithelium of salivary glands. Microsc Res Tech. 27: 25-45.
- 26. Samuelson, D.A. (2007) Textbook of Veterinary Histology. Saunders Elsevier, St Louis Missouri, USA.
- 27. Sato, A., Miyoshi, S. (1998) Cells in the duct system of the rat submandibular gland. Eur J Morphol. 36: 61-66.
- Scott, J., Burns, J., Flower, E.A. (1988) Histological analysis of parotid and submandibular glands in chronic alcohol abuse: a necropsy study. J Clin Pathol. 41: 837-840.
- 29. Scott, J. (1977) Degenerative changes in the histology of the human submandibular salivary gland

The submandibular salivary gland microscopic...

occurring with age. J Biol Buccale. 5: 311-319.

- Khojasteh, S.M.B., Delashoub, M. (2012) Microscopic anatomy of the parotid and submandibular salivary glands in European hamster (*Cricetus cricetus L.*). Int Res J Appl Basic Sci. 3: 1544-1548.
- 31. Silvia, E., Stella, M.C., Casanave, E.B. (2005) Histological Study of the Salivary Glands in Zaedyus pichiy (Mammalia, Xenarthra, Dasypodidae). Int J Morphol. 23: 19-24.
- 32. Singh, I. (2006) Textbook of Human Histology. Jaypee Brothers, New Delhi, India. p. 231-234.
- 33. Tandler, B., Nagato, T., Carleton, J.P. (1998) Ultrastructure of the binary parotid glands in the freetailed bat, Tadarida thersites. II. Accessory parotid gland. Anat Rec. 251: 122-35.
- 34. Vissink, A., Mitchell, J.B., Baum, B.J., Limesand, K.H., Jensen, S.B., Fox, P.C., et al. (2010) Clinical management of salivary gland hypofunction and xerostomia in head-and-neck cancer patients: successes and barriers. Int J Radiat Oncol Biol Phys. 78: 983-991.
- 35. Watanabe, L., Seguchi, H., Oxada, T., Kobayashi, T., Jin, Q.S., Jiang, X.D. (1996) Fine structure of the acinar and duct cell component in the parotid and submandibular glands of the rat: a TEM, SEM and HRSEM study. Histol Histopathol. 11: 103-110.
- 36. Yazdani Moghaddam, F., Darvish, J., Mahdavi Shahri, N., Abdulamir, A.S., Mousavi, M., Daud, S.K. (2009) Comparative histological and histochemical inter-species investigation of mammalian submandibular salivary glands. Res J Appl Sci. 4: 50-56.
- Zhang, X., Li, J., Liu, X.Y., Sun, Y.L., Zhang, C.M., Wang, S.L. (2005) Morphological characteristics of submandibular glands of miniature pig. Chin Med J. (Engl). 118: 1368-1373.
- 38. Zhou, J., Wang, H., Yang, G., Wang, X., Sun, Y., Song, T., et al. (2010) Histological and ultrastructural characterization of developing miniature pig salivary glands. Anat Rec. (Hoboken). 293: 1227-1239.

مجله طب دامی ایران، ۱۳۹۲، دوره ۷، شماره ۲، ۱۲۲ – ۱۱۷

مورفولوژی میکروسکوپی غده برقی تحت فکی در رت های (Giant pouched) آفریقایی

ایکپگبو^{*} ندبدوم نادوزی اگبکورو گروه آناتومی دامپزشکی، دانشگاه کشاورزی مایکل اوکبارا، آبیا، نیجریه (دریافت مقاله: ۲۲ اسفند ماه ۱۳۹۱، پنیرش نهایی: ۲۴ اردیبهشت ماه ۱۳۹۲)

چکیدہ

زمینه مطالعه: اطلاعات جامعی در خصوص بافت شناسی رت آفریقایی (Giant pouched) و جود ندارد. هدف: تعیین ویژگی های بافت شناسی بافت غده بزاقی رت آفریقایی (Giant pouched) می باشد. روش کار : مور فولوژی و بافت شناسی میکروسکوپی غده بزاقی تحت فکی در رت آفریقایی (Giant pouched) مورد مطالعه قرار گرفت. نتایج: یافته های بافت شناسی حکایت از و جود آسینی های ترشحی سروزی و موکوسی دارد. برخی از سلول های موکوسی وضعیت سروز (demilumes) را نشان دادند. سلول های میو اپی تلیال در اطراف موکوسی غده بر خوردارند، مجاری نردبانی ملاحظه گردید. نواحی سروزی غده با مجاری داخل لوبولی متصل شده از اندازه بزرگتری نسبت به نواحی موکوسی غده بر خوردارند، مجاری داخل غده ای مجاری مخطط و نردبانی باسلول های استوانه ای و معیی پوشیده شده است. مجرای ترشحی خارجی با سلول های مکعبی مخطط پوشیده شده است. نواحی سروزی بزرگ غده نشان دهنده نیاز به فعالیت آنزیمی بیشتر در محوطه دهانی بوده ضمن اینکه غده در موکوسی مخطط پوشیده شده است. نواحی سروزی بزرگ غده نشان دهنده نیاز به فعالیت آنزیمی بیشتر در محوطه دهانی بوده ضمن اینکه غدد موکوسی به تولید موکوس کمک کرده و منجر به روان شدن مجرای گوارشی می شود. نتیجه گیری نهایی: در این مطالعه، برای اولین بار هیستولوژی طبیعی غده بزاقی تحت فکی این گونه نشان داده شده است که می تواند به انجام تحقیقات بیشتر و بویژه

واژه های کلیدی: غده تحت فکی، بافت شناسی، سلول های میواپی تلیال، رت آفریقایی

*)نویسنده مسؤول: تلفن: ۲۳۴ ۸۰۶۰۷۷۵۷۵۴ نمابر: ۲۳۴ ۸۰۶۰۷۷۵۷۵۴ *۲۳۴ Kos